

#### Smile Designs

Dr Fotini N. Chrisopoulos DDS, MSc Prosthodontist- Implantologist



#### Case 1:

Full mouth reconstruction on implants
Maxillary overdenture on 4 implants
Mandibular Fixed implant supported Bridge

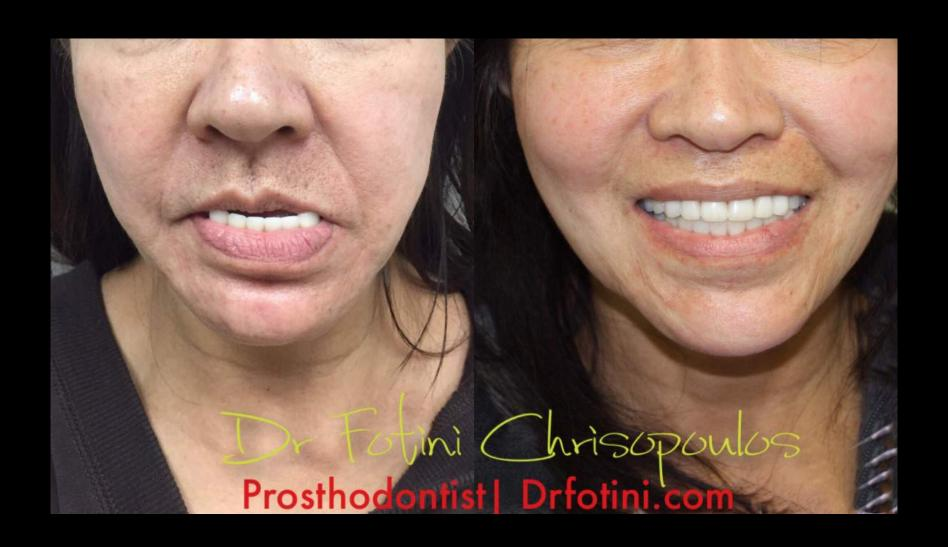

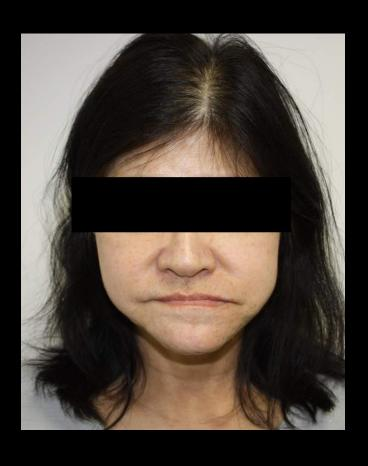

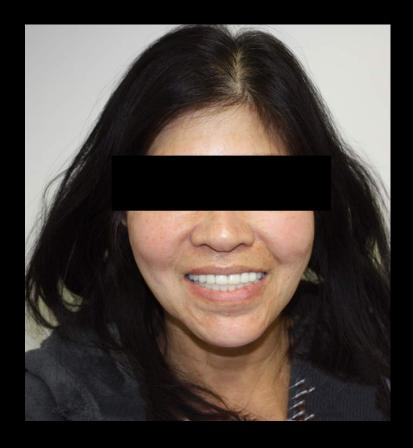

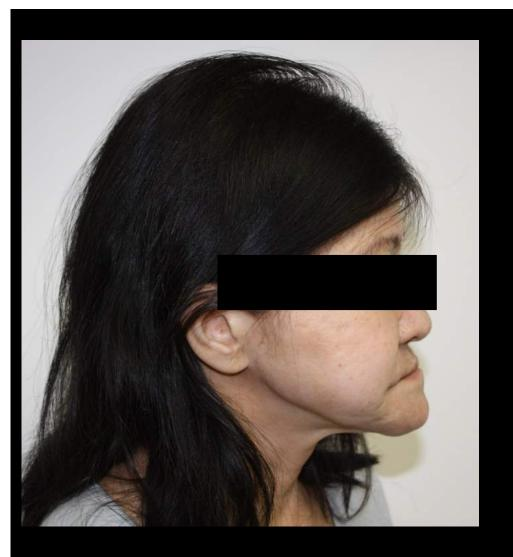

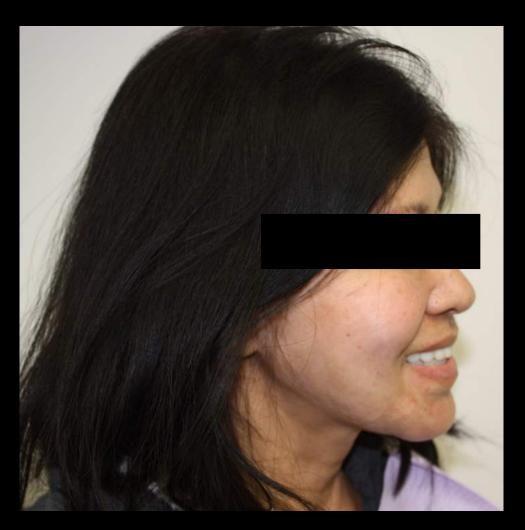

# Case 2 Full mouth reconstruction on implants After picture is after immediate loading the implants at time of surgery (provisional phase)

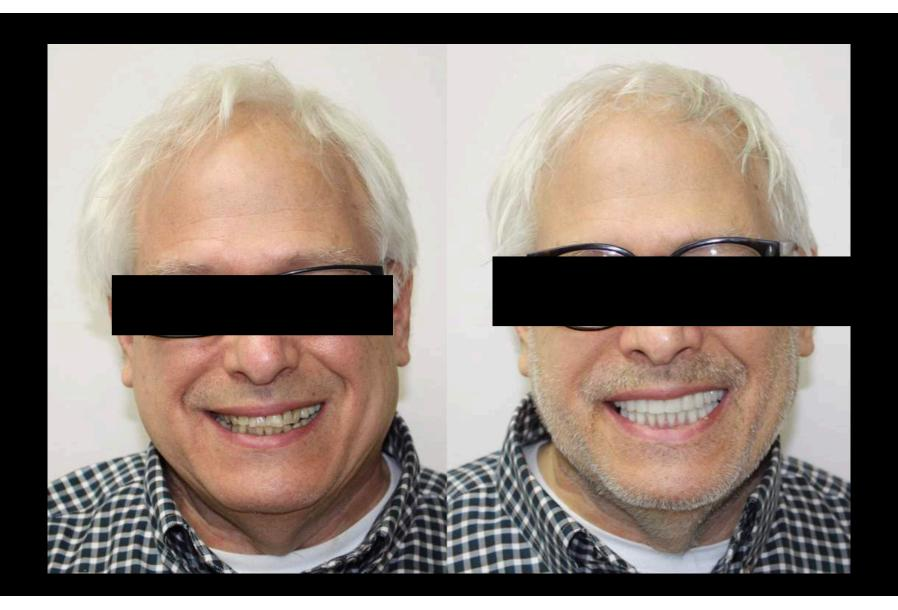

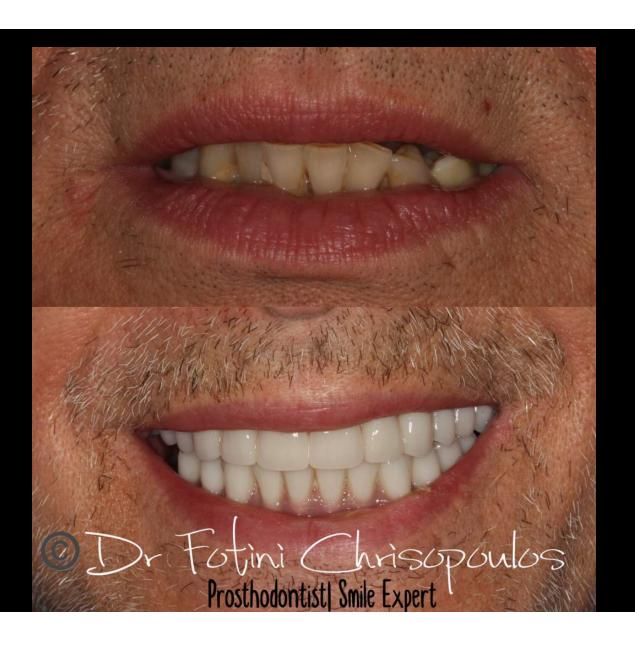

#### Case 3 Porcelain Veneers

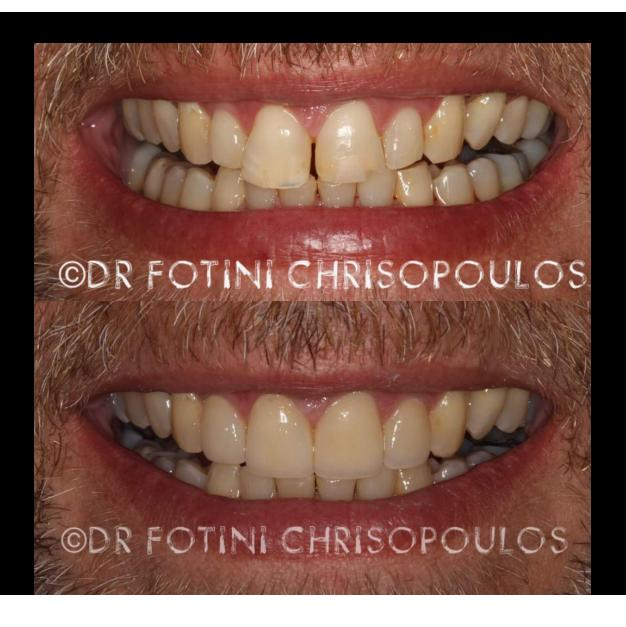

#### Case 4 Porcelain Veneers

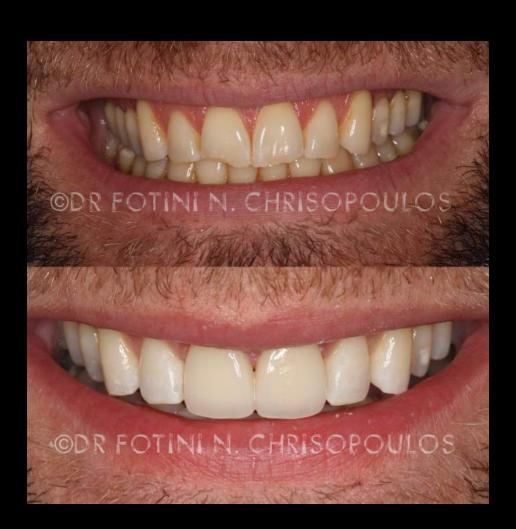

### Case 5 Smile Makeover with Porcelain Veneers and crowns

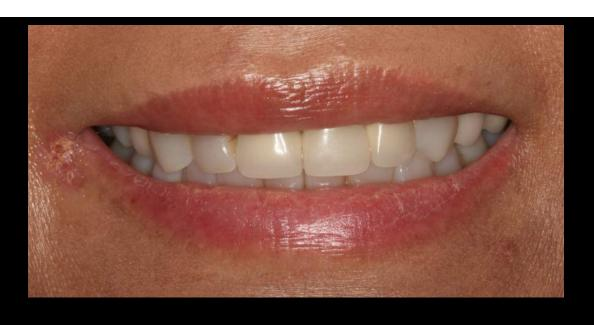

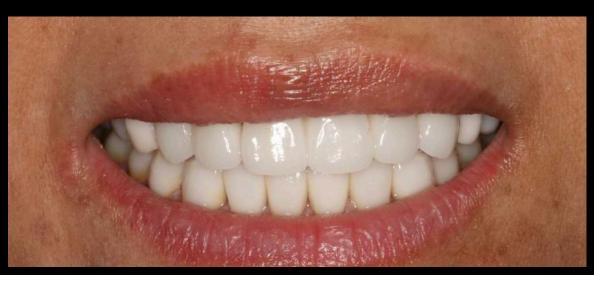

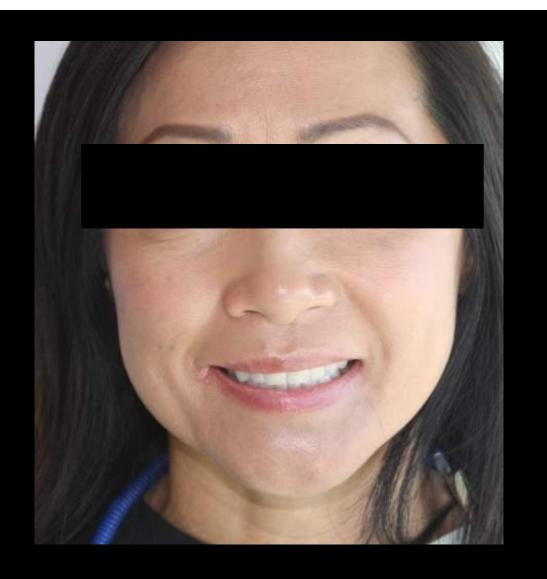

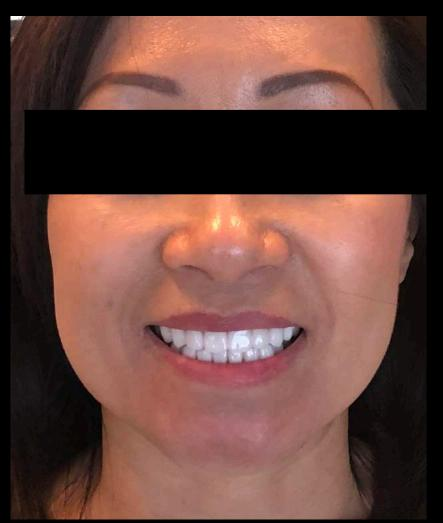

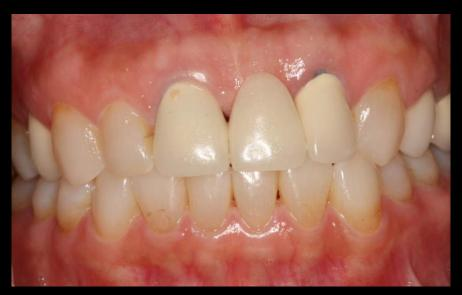

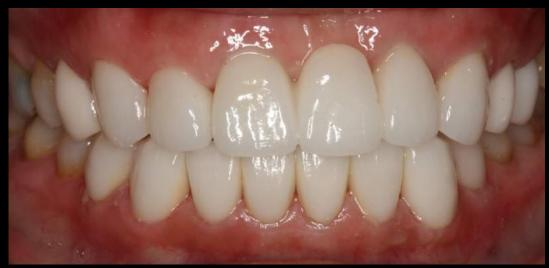

## Case 6 Correcting previous implant crowns with Customized implant crowns

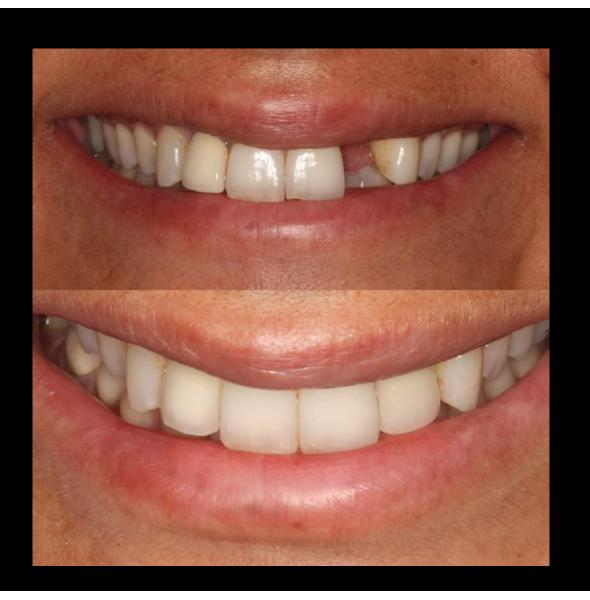

### Case 7 Full mouth Reconstruction with anterior Porcelain veneers and posterior crowns

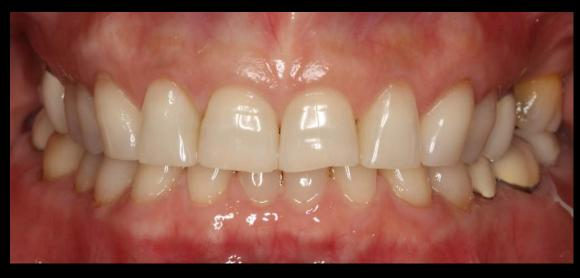

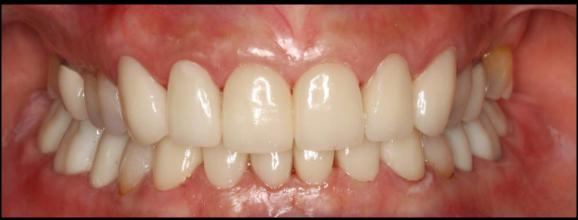

### Case 8 Full mouth Reconstruction with anterior Porcelain veneers and posterior crowns

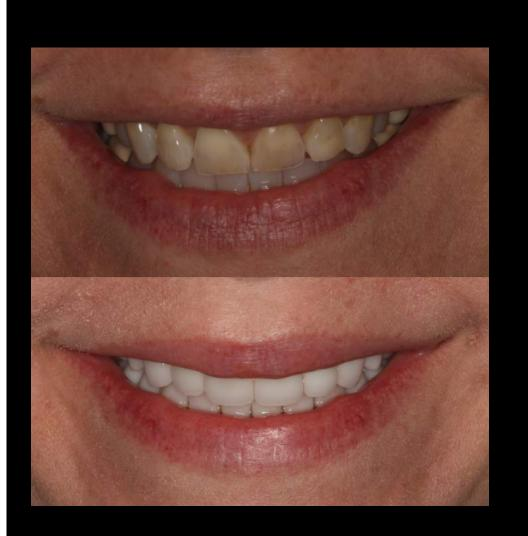

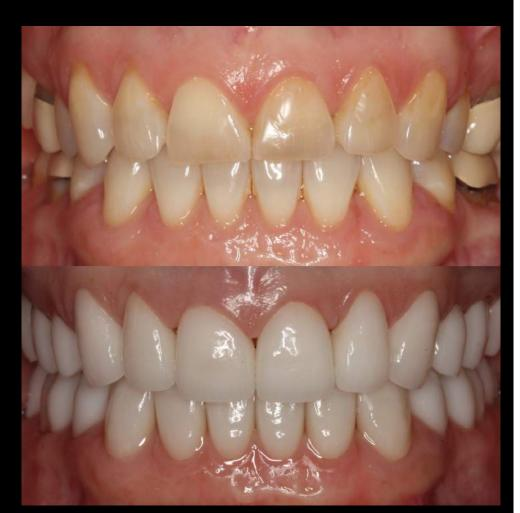

## Case 9 Restoring a smile with anterior porcelain crowns

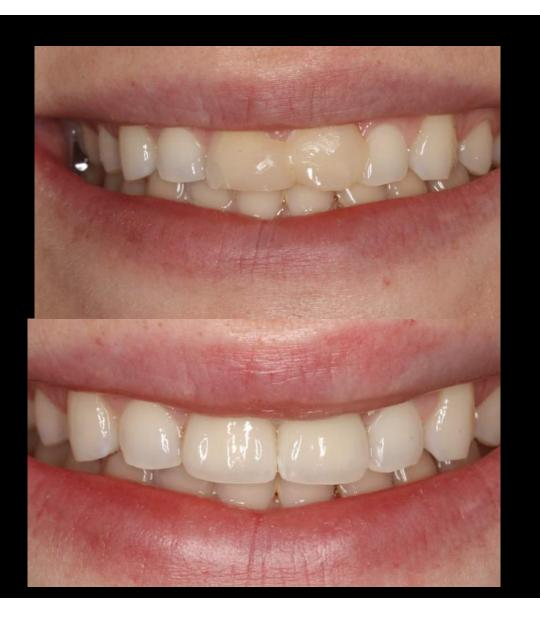

## Case 10 Restoring a smile with anterior porcelain veneers and posterior crowns

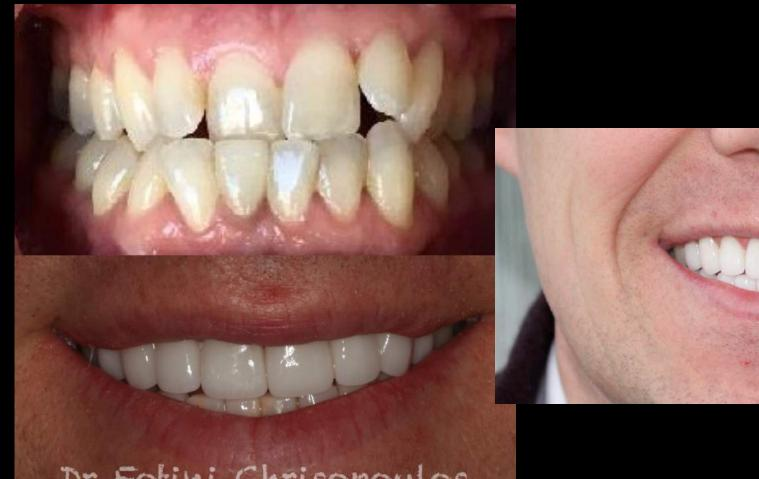

Dr Fotini Chrisopoulos